

CASE

Dr. R. G. Wiseman Pinto

Professor of Pathology

Former HOD, Goa Medical College

Former Dean, Goa University

Case

46 y F

Retrouterine mass

Imaging

FNAC

Histopathology

IHC

NGS











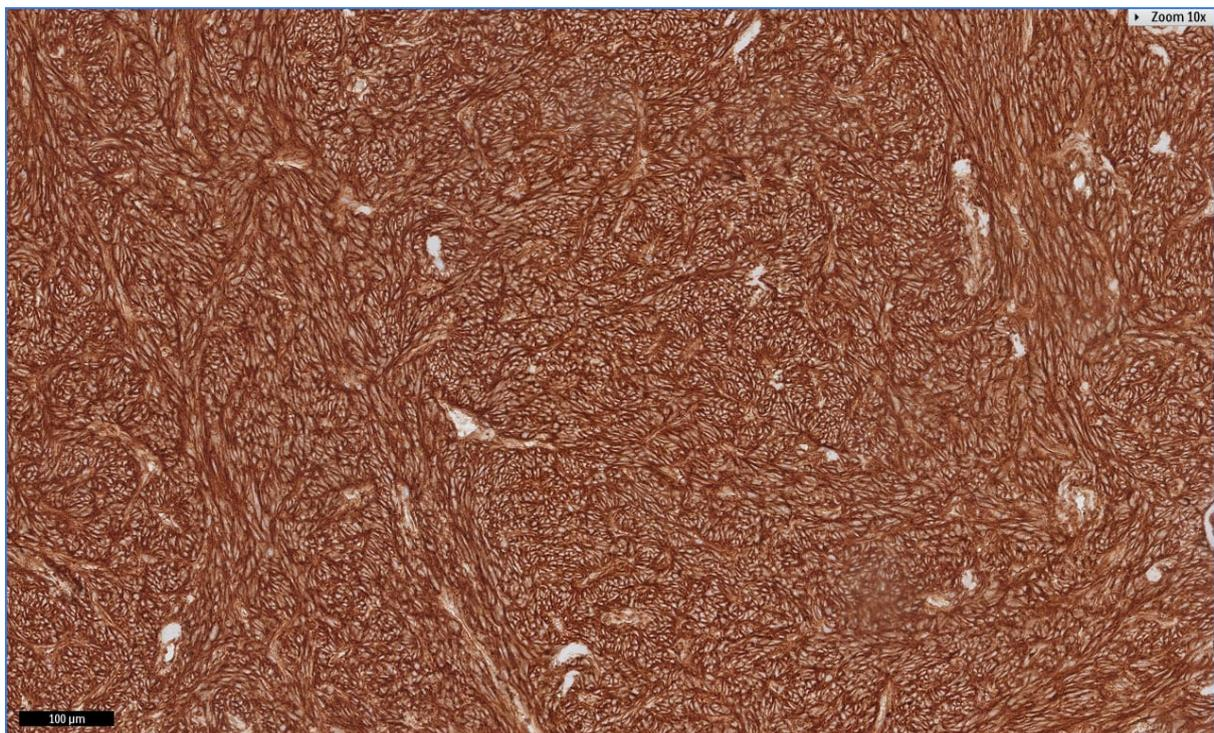

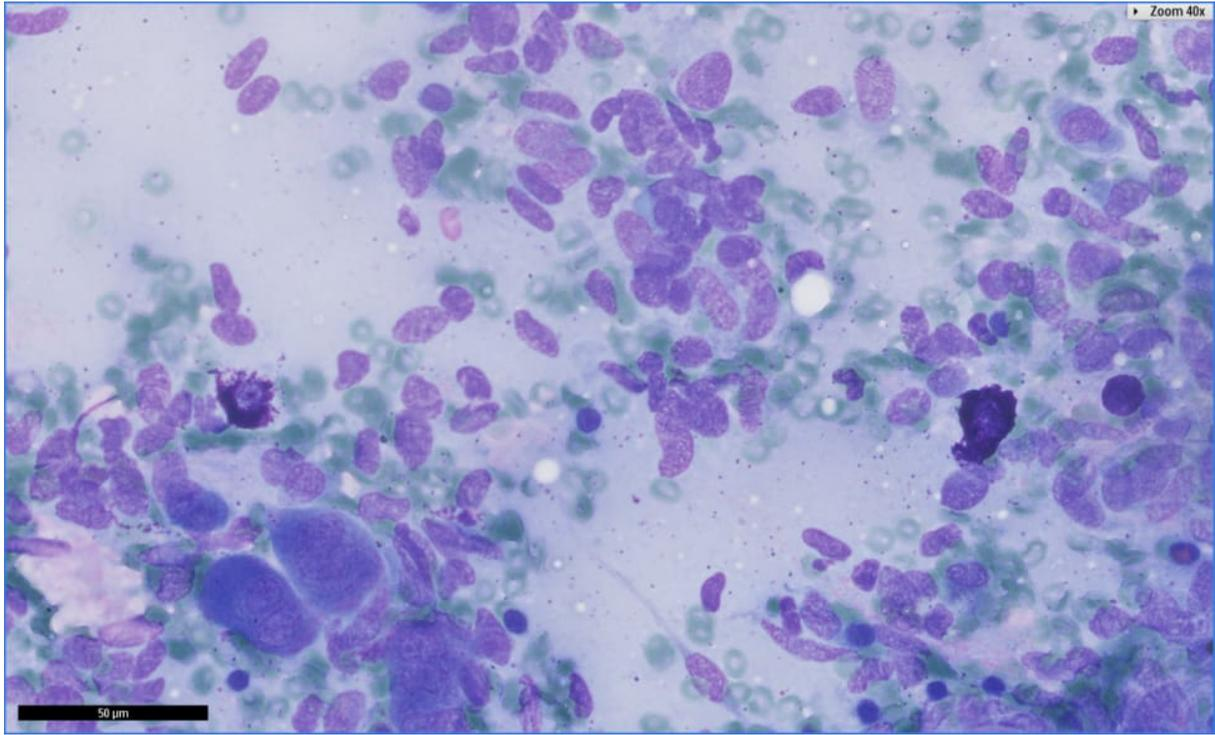

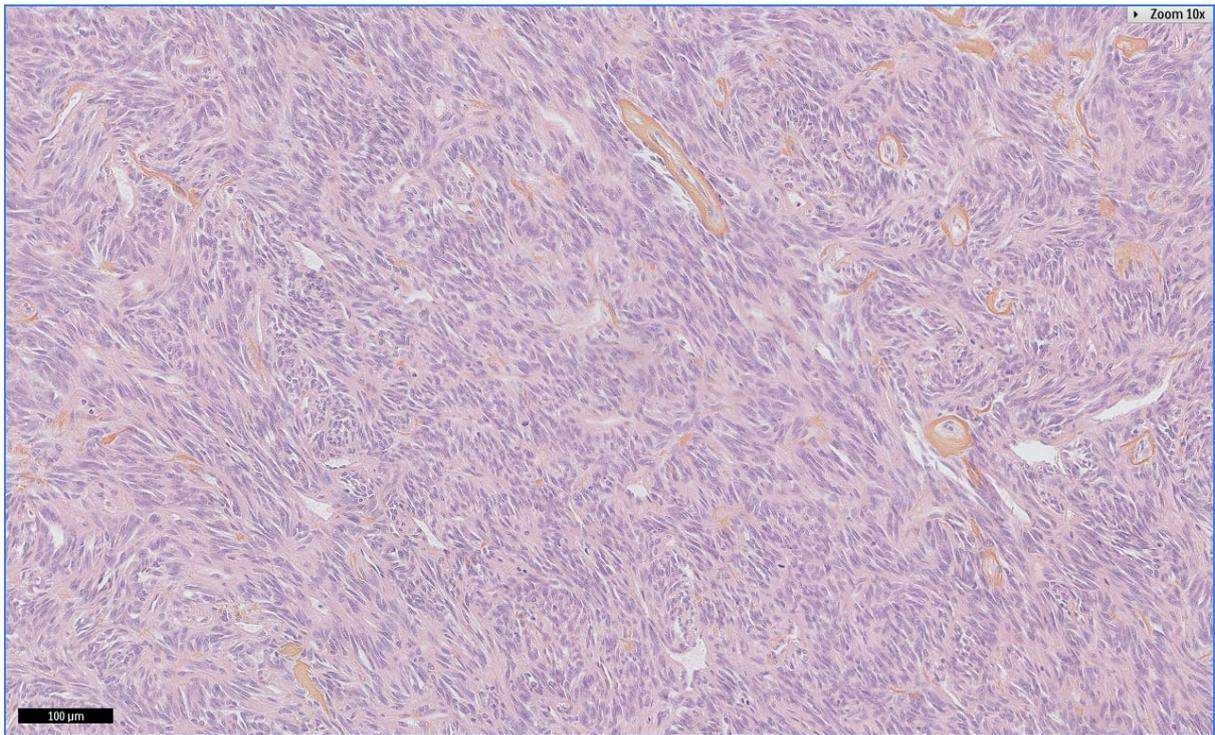

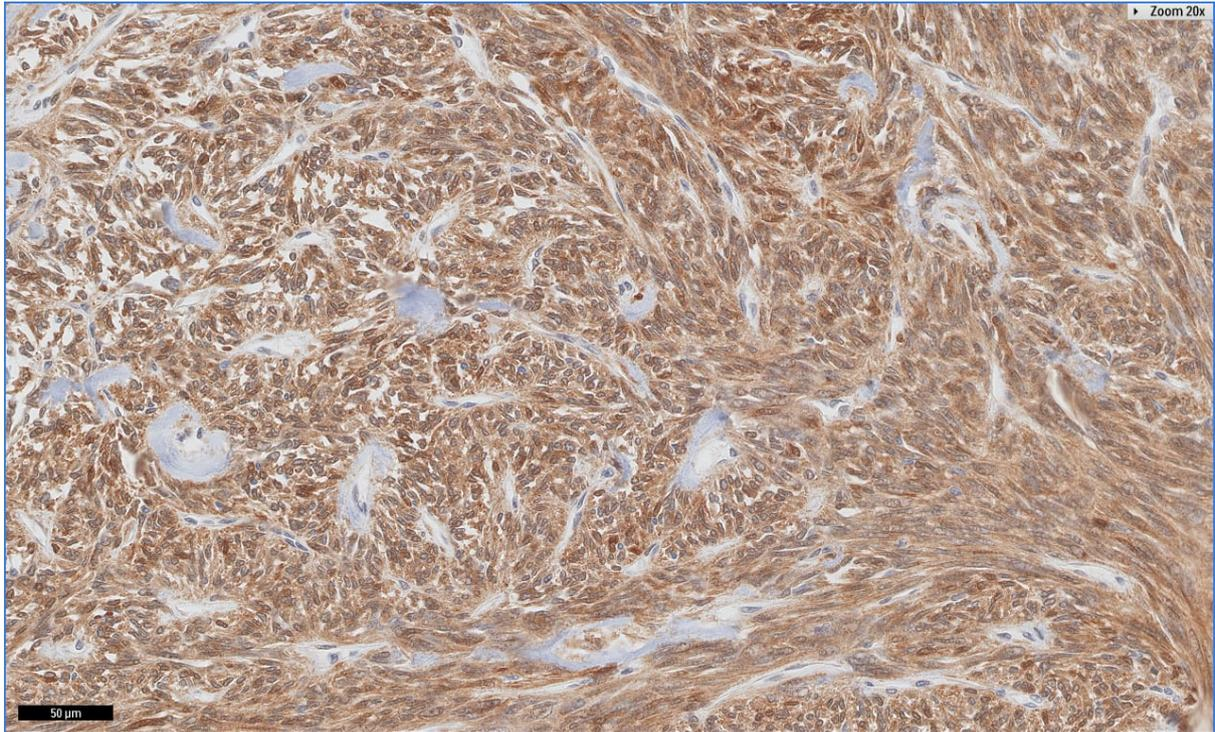

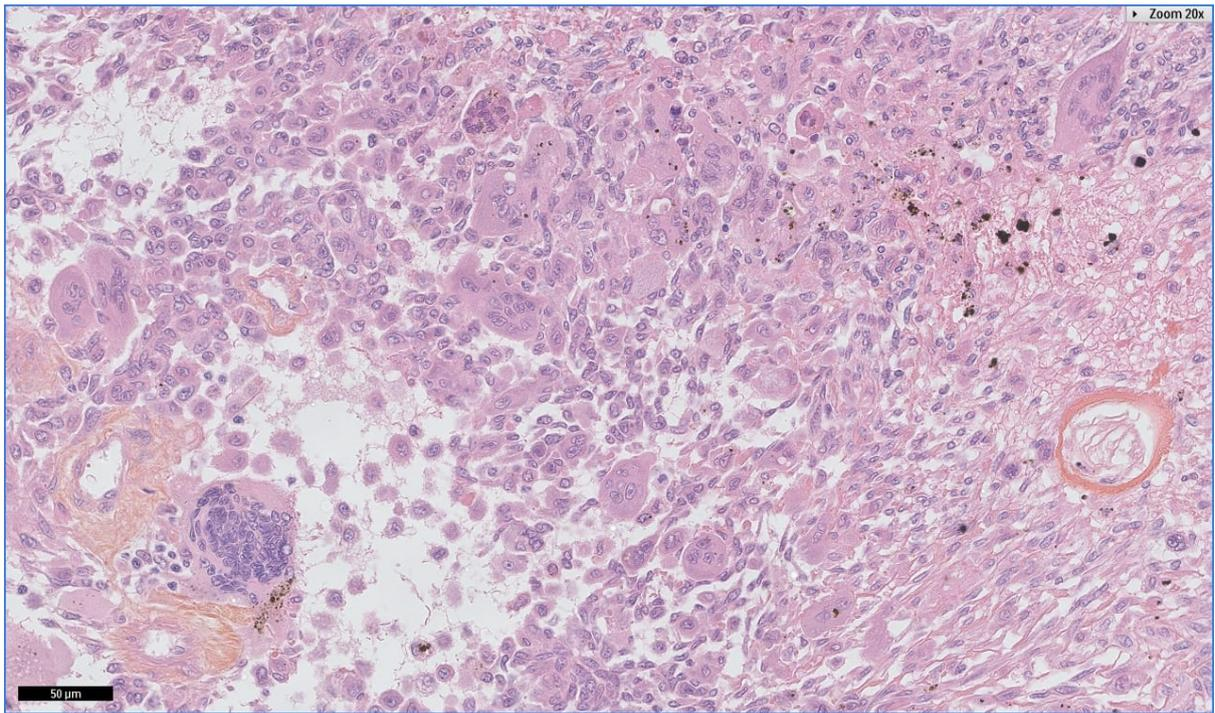

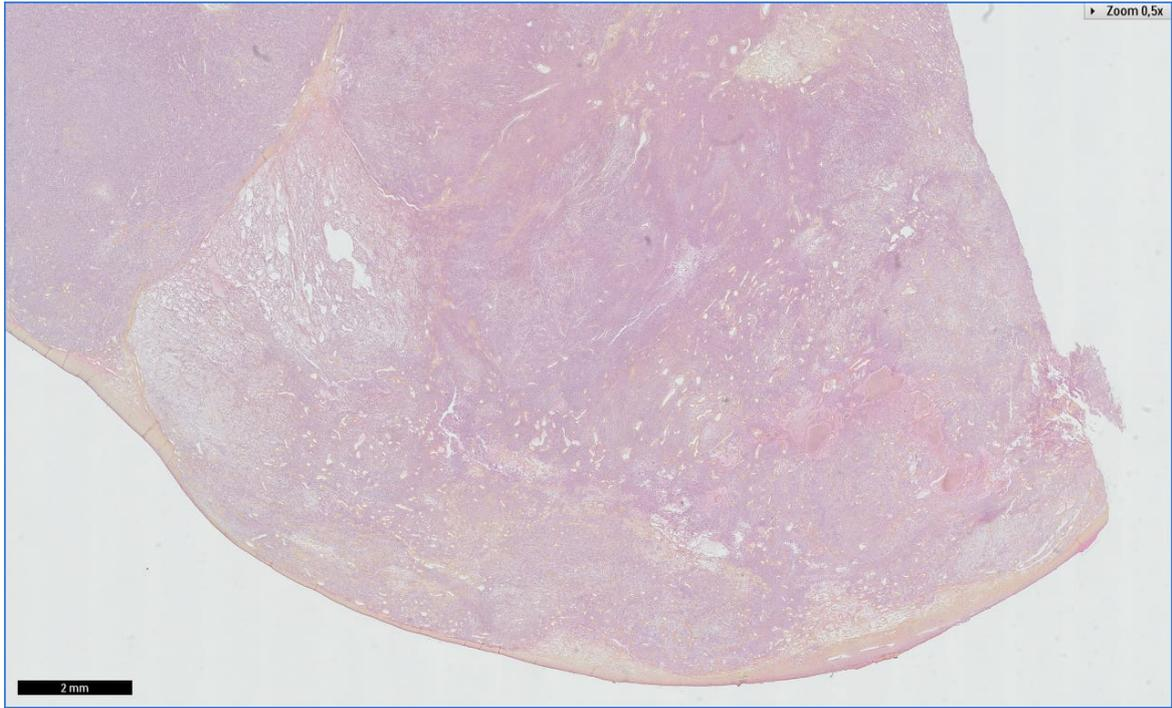

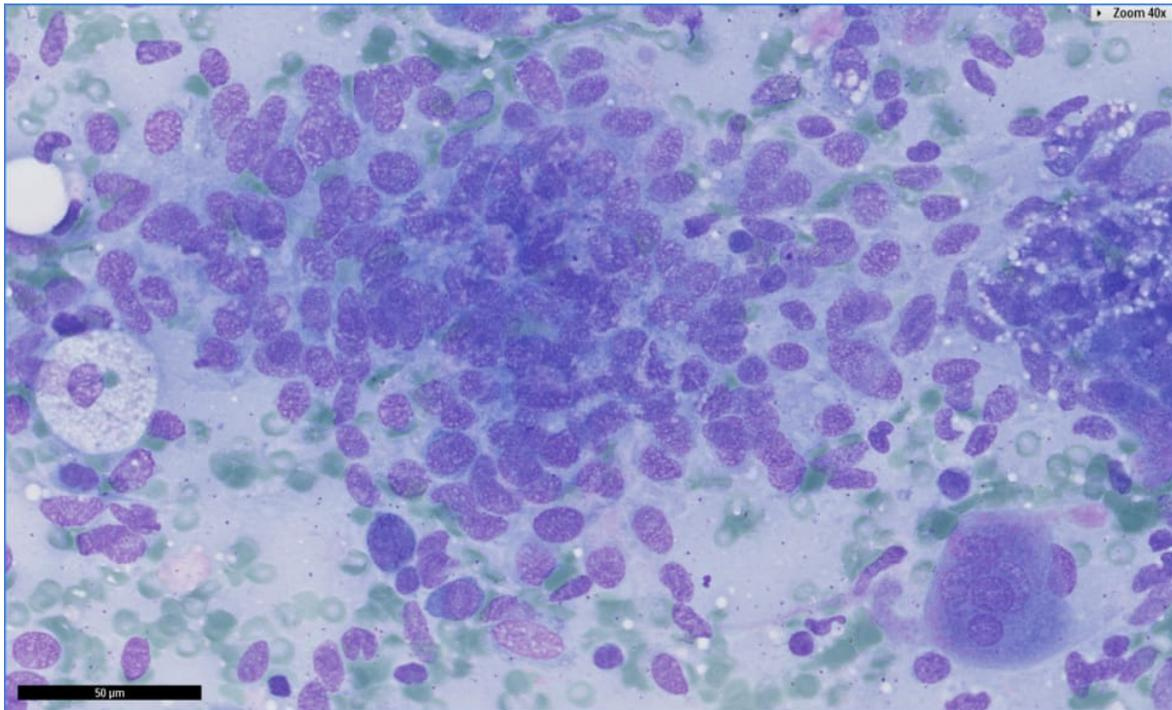

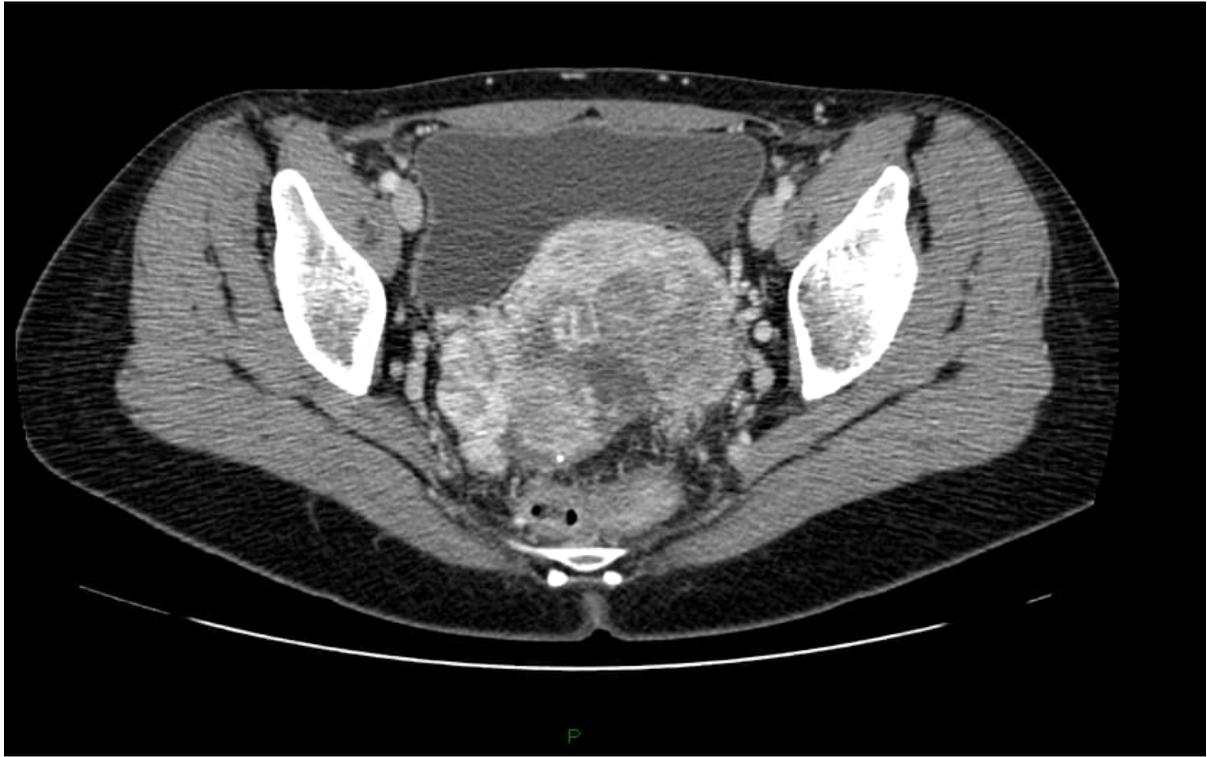

Diagnosis

Solitary Fibrous Tumor
of the Retrouterine region

(Dr. R.G. Wiseman Pinto is a Professor of Pathology, former Head of Department at Goa Medical College, former Dean of Goa University, and the current President of the Asian Society of Cytopathology.)